Les 2 compartiments du bras



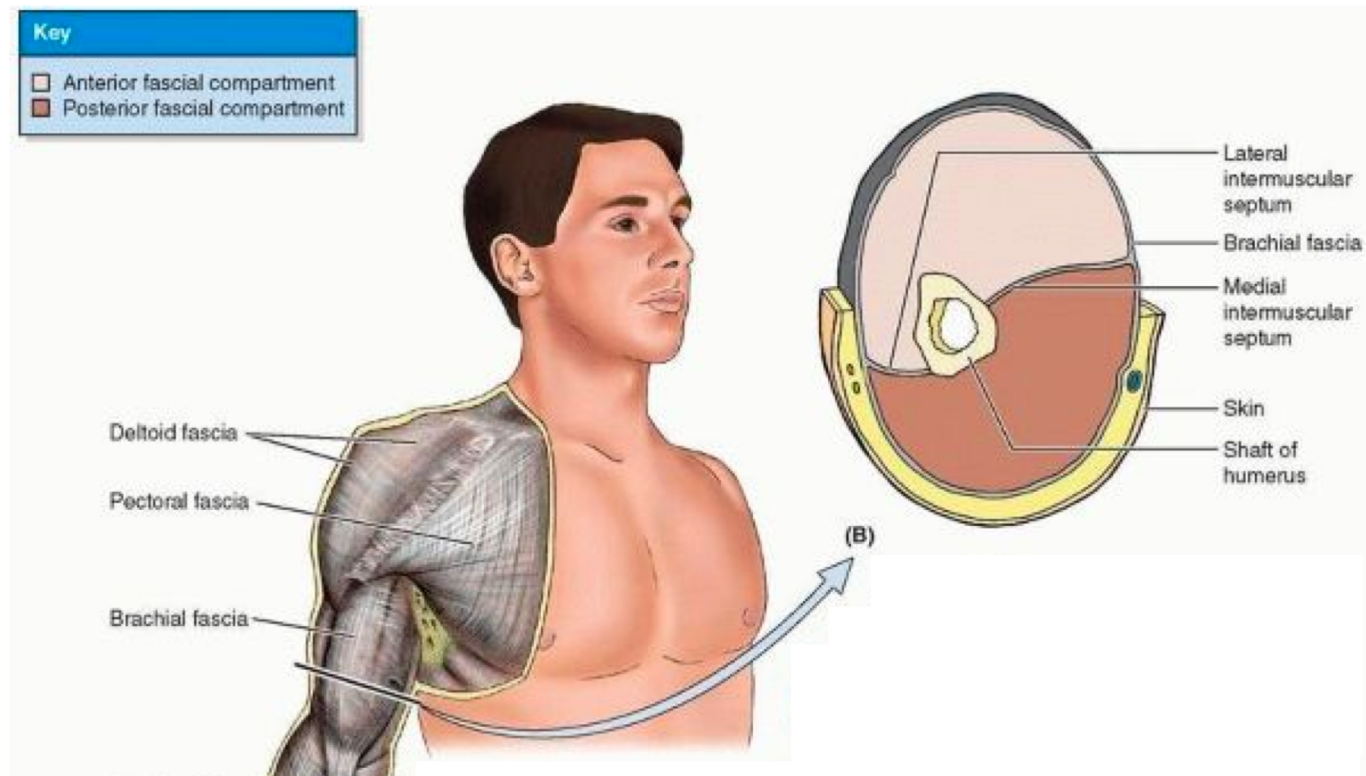

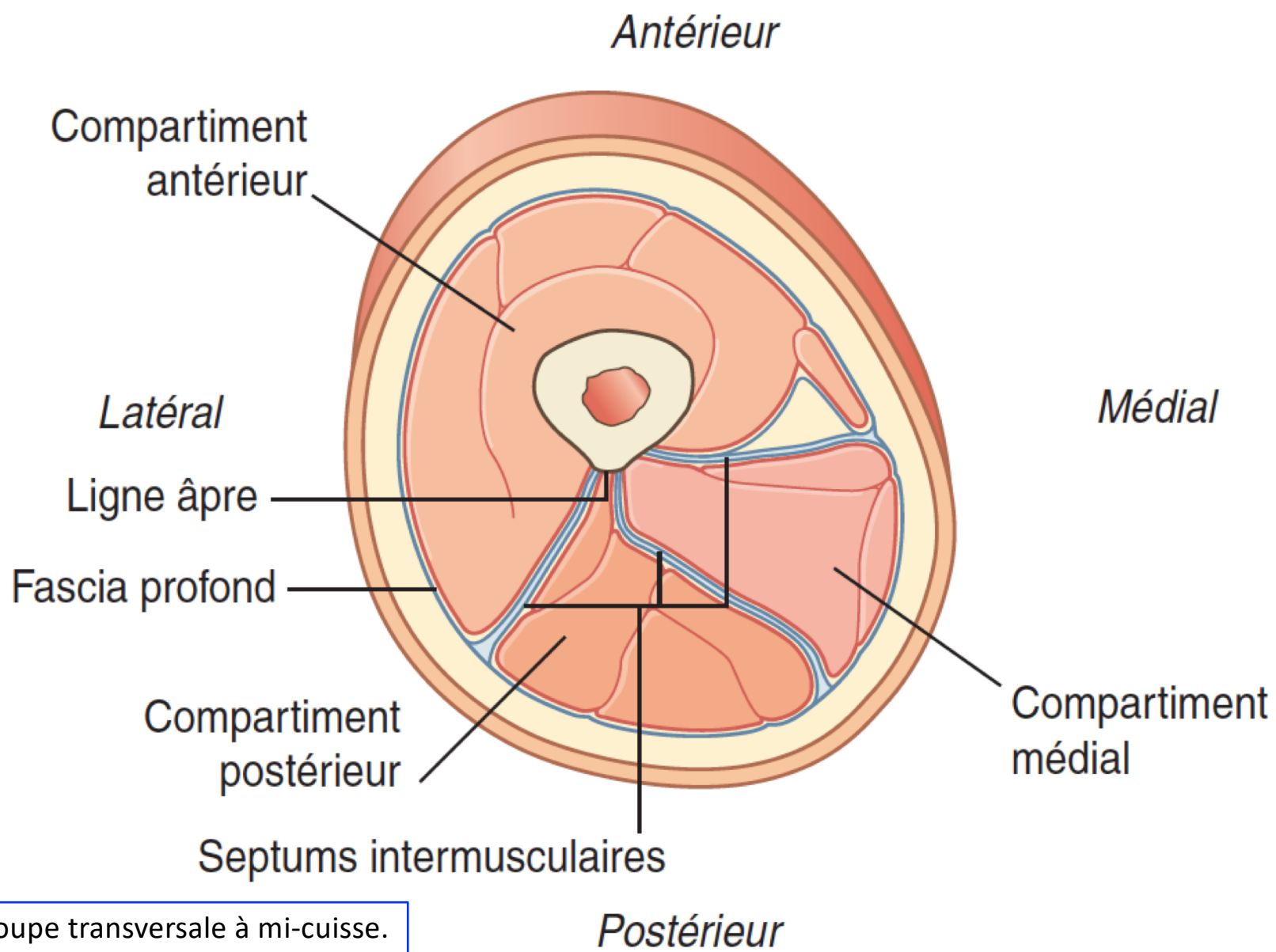

Figure 6.56. Coupe transversale à mi-cuisse.

Plan superficiel



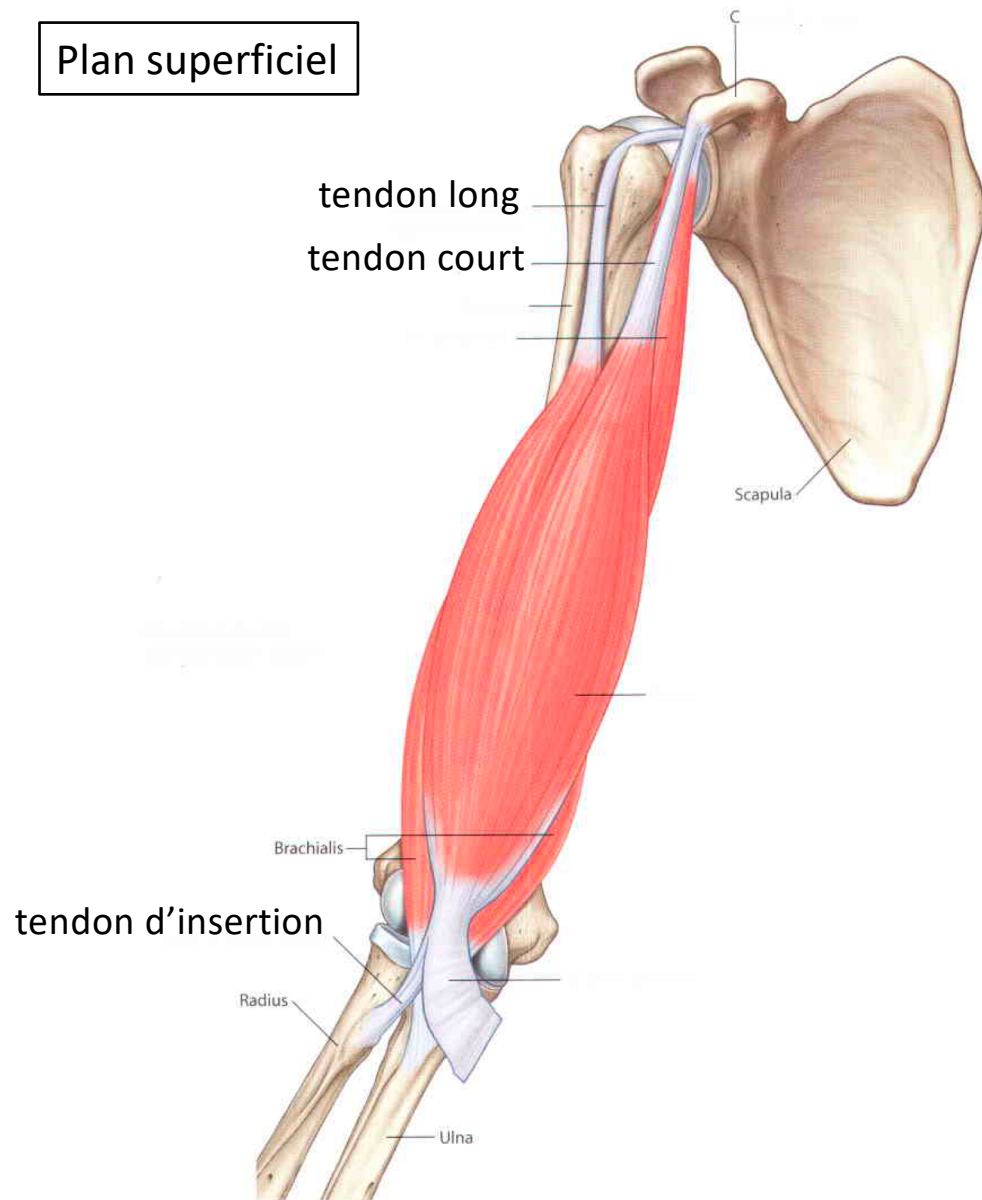

Plan profond

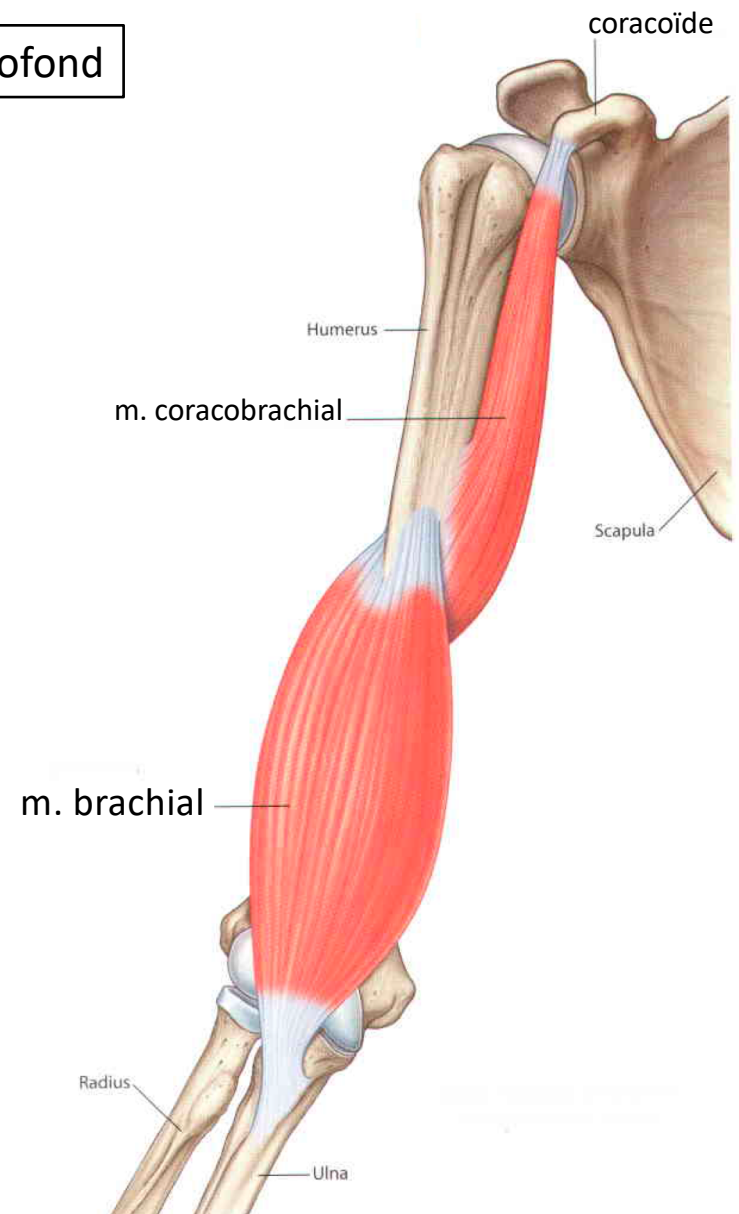

Bourse séreuse



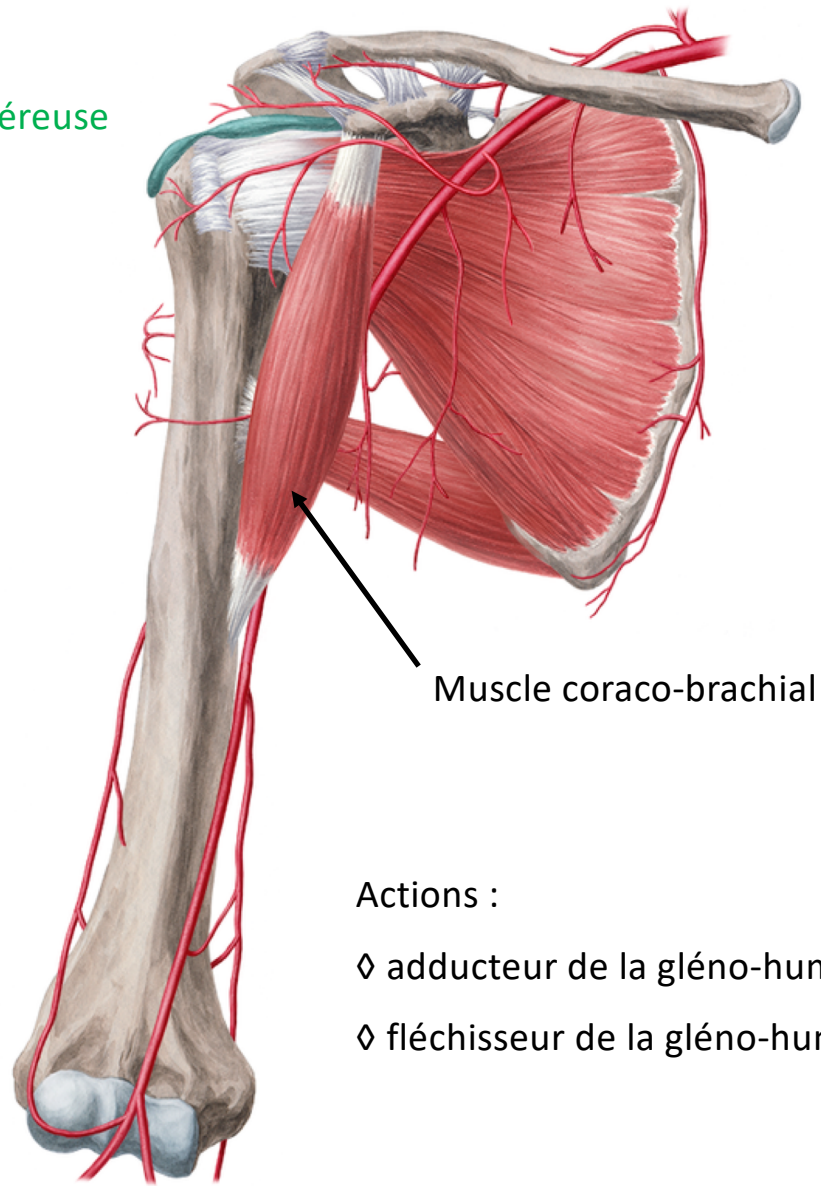

Actions :

- ◇ adducteur de la gléno-huméral
- ◇ fléchisseur de la gléno-huméral

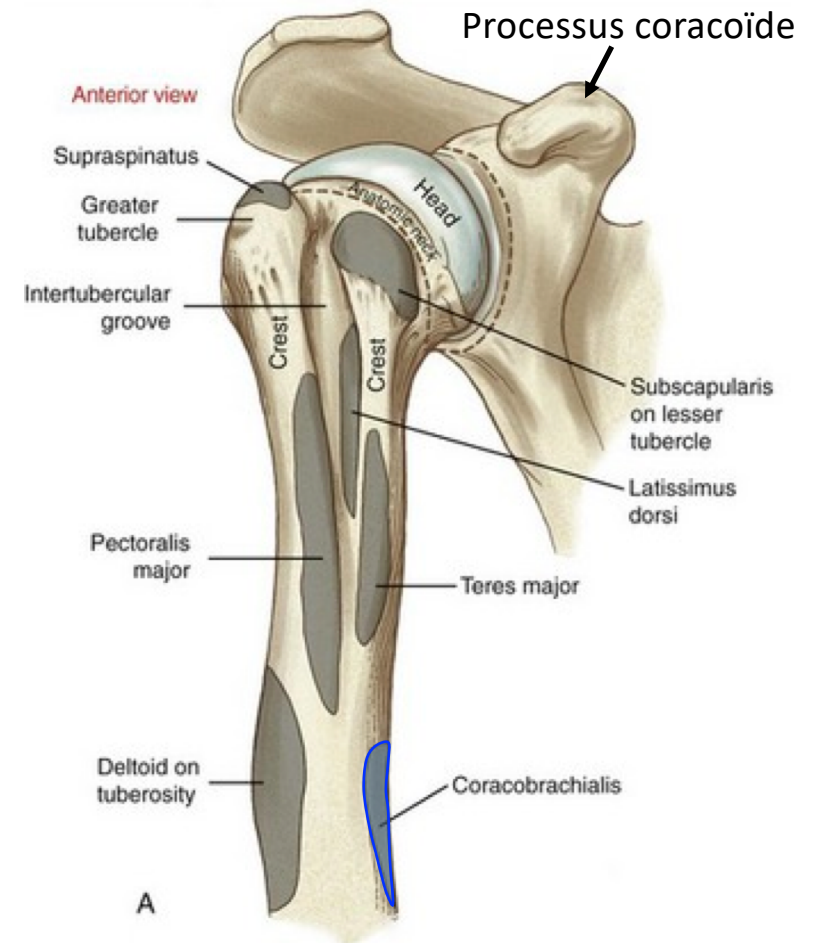

Plan profond

Musculus brachialis

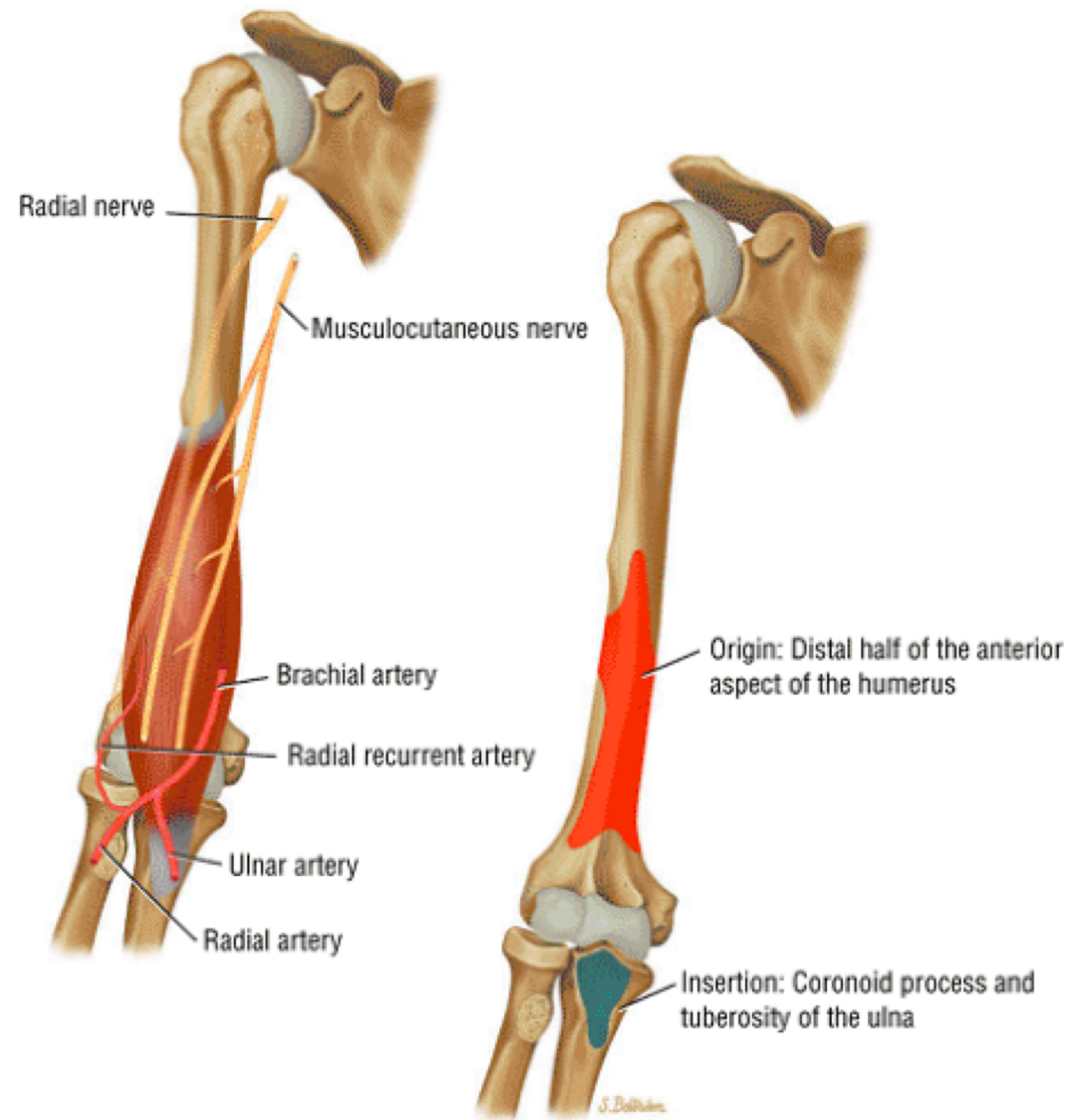

Le muscle triceps

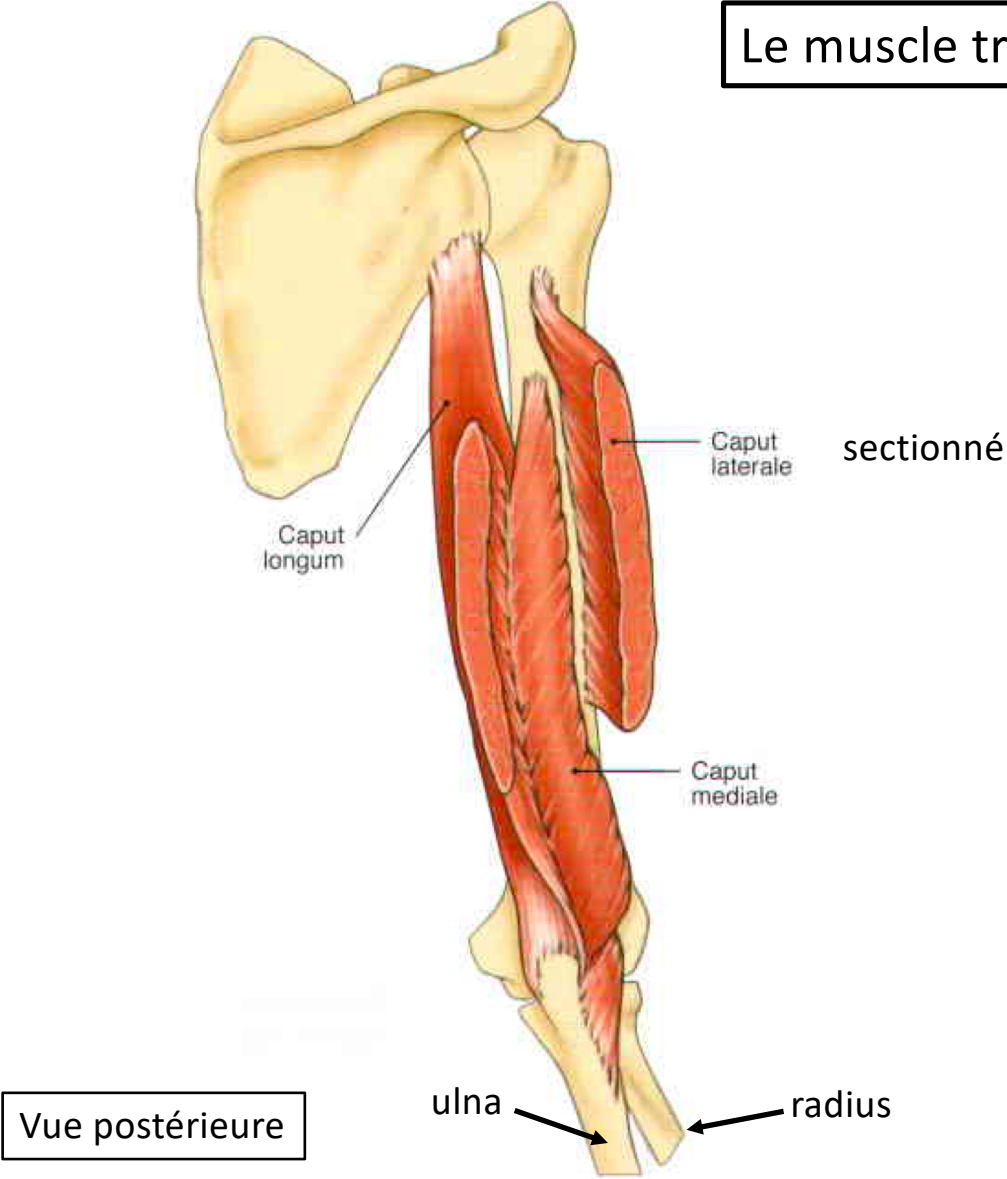

Tubercule supra-glénoïdal :
origine du **chef long** du
Muscle biceps

Tubercule infra-glénoïdal :
origine du **chef long** du
Muscle triceps



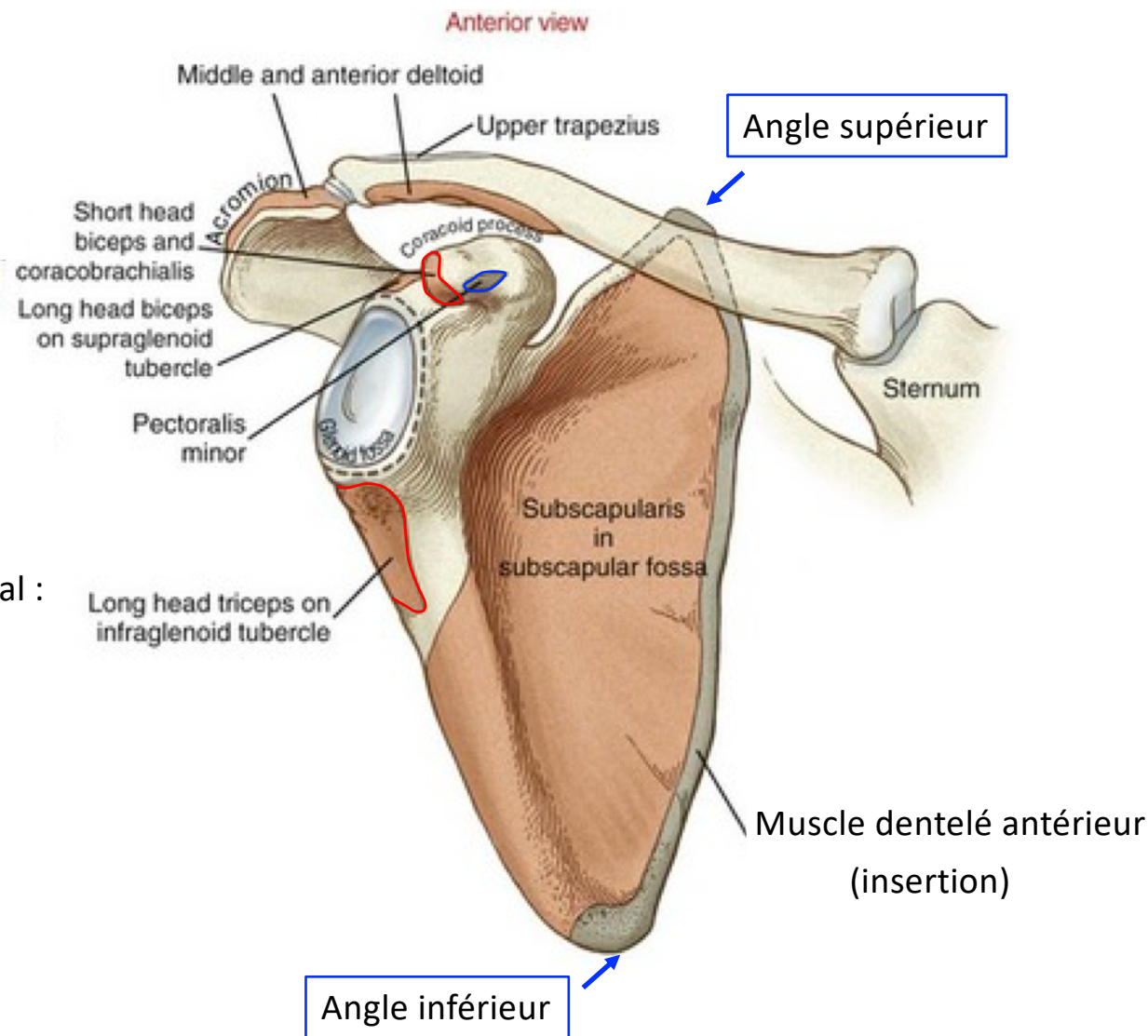

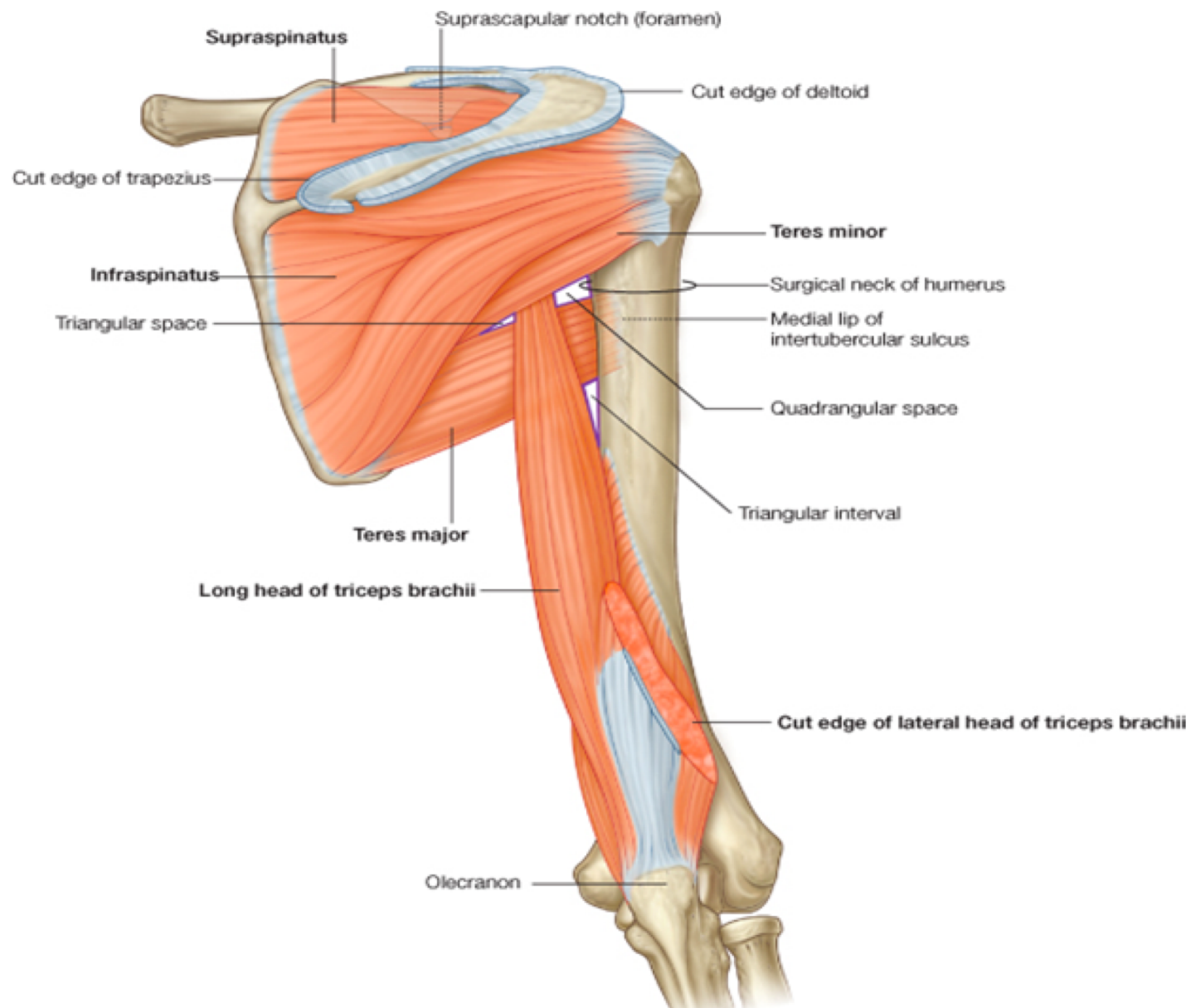

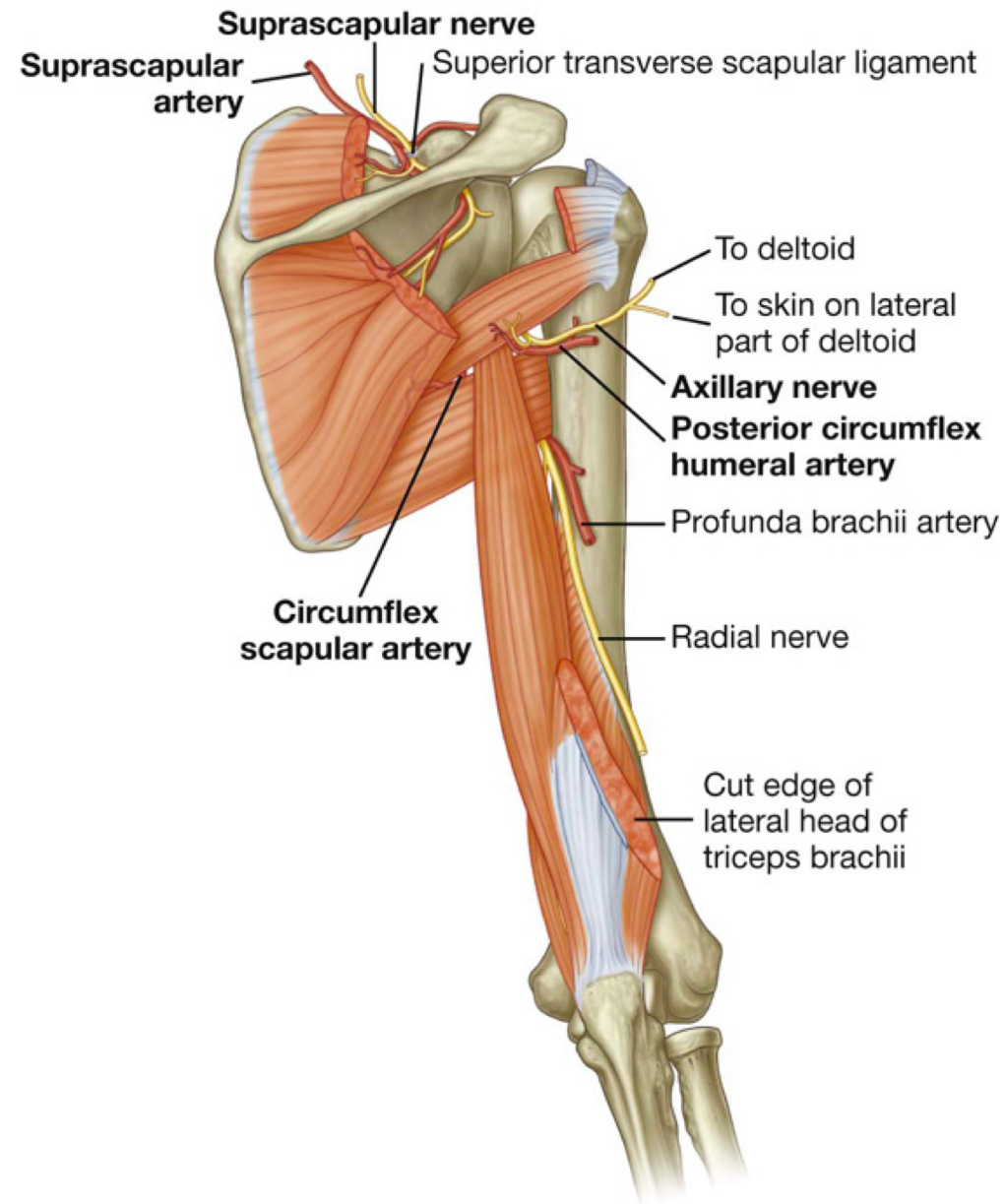

Les 3 muscles du compartiment antérieur du bras

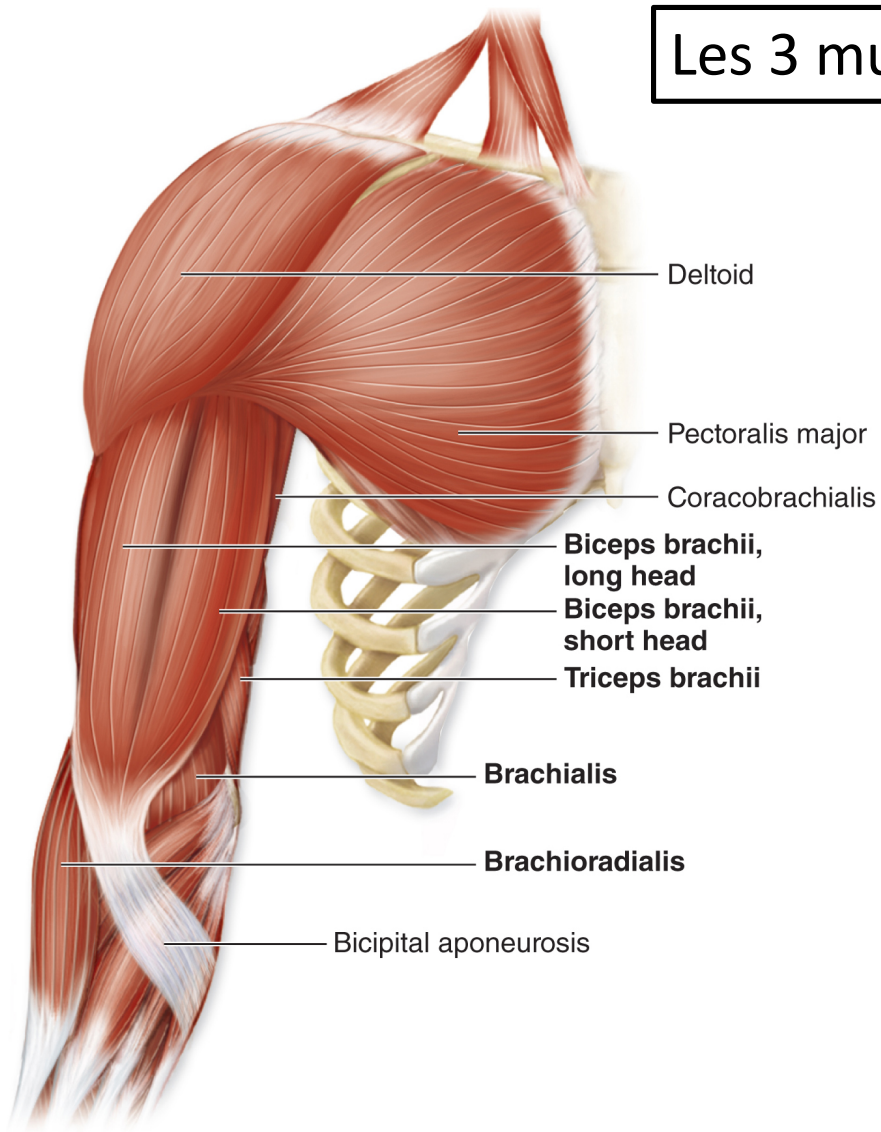

(a) Anterior view

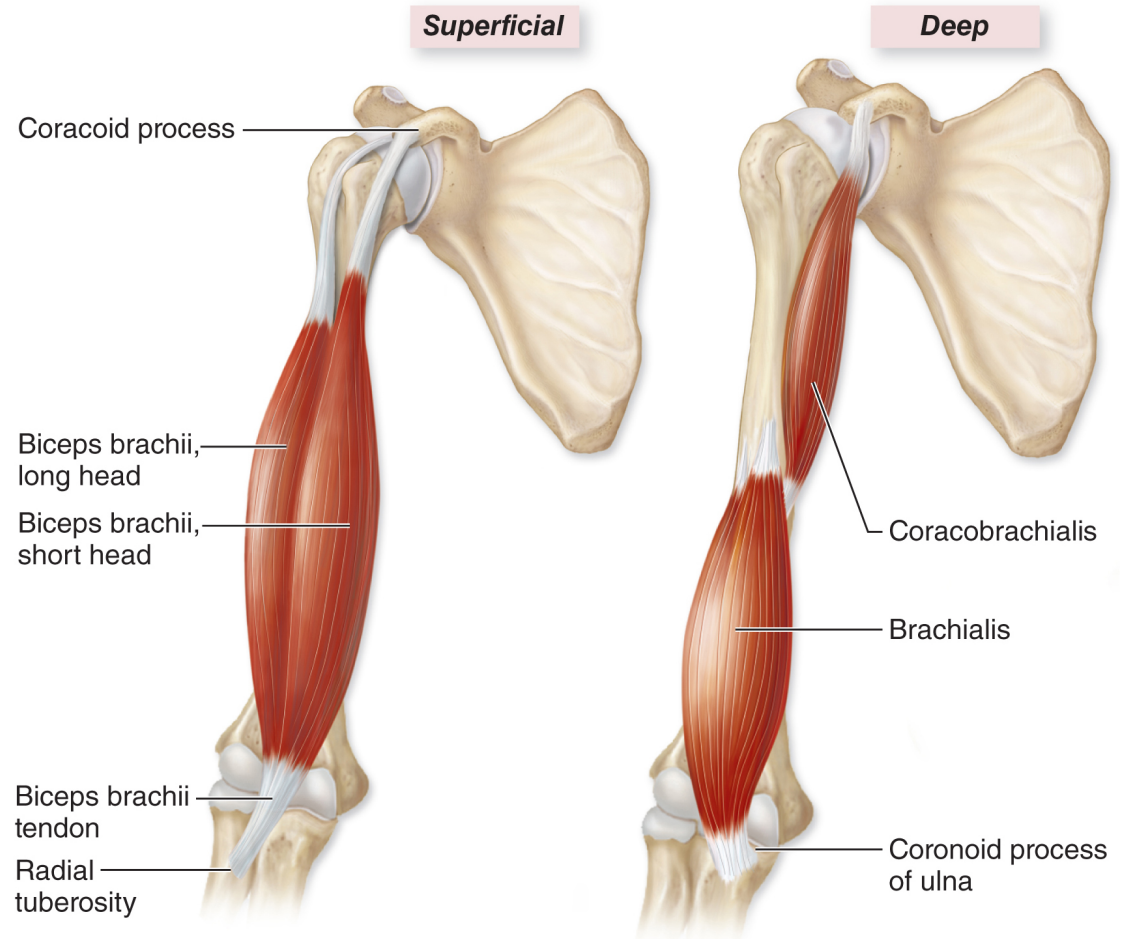

(b) Anterior muscles

Le muscle triceps



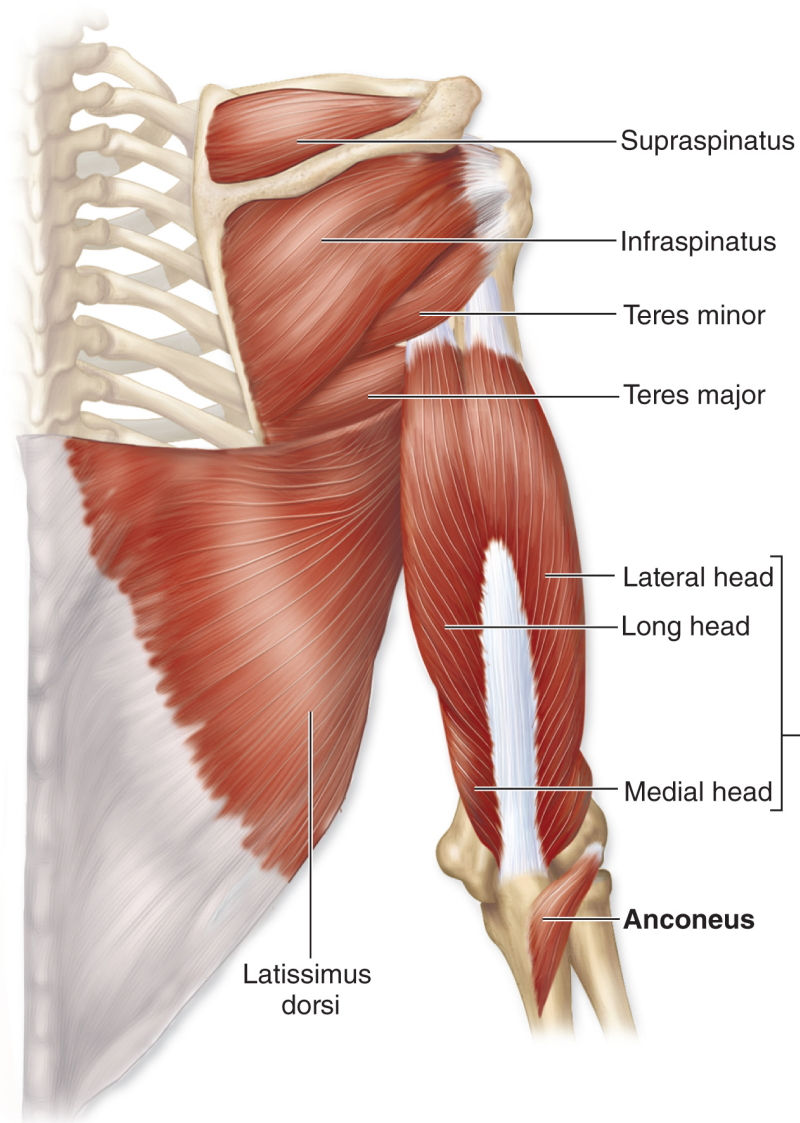

(a) Posterior view



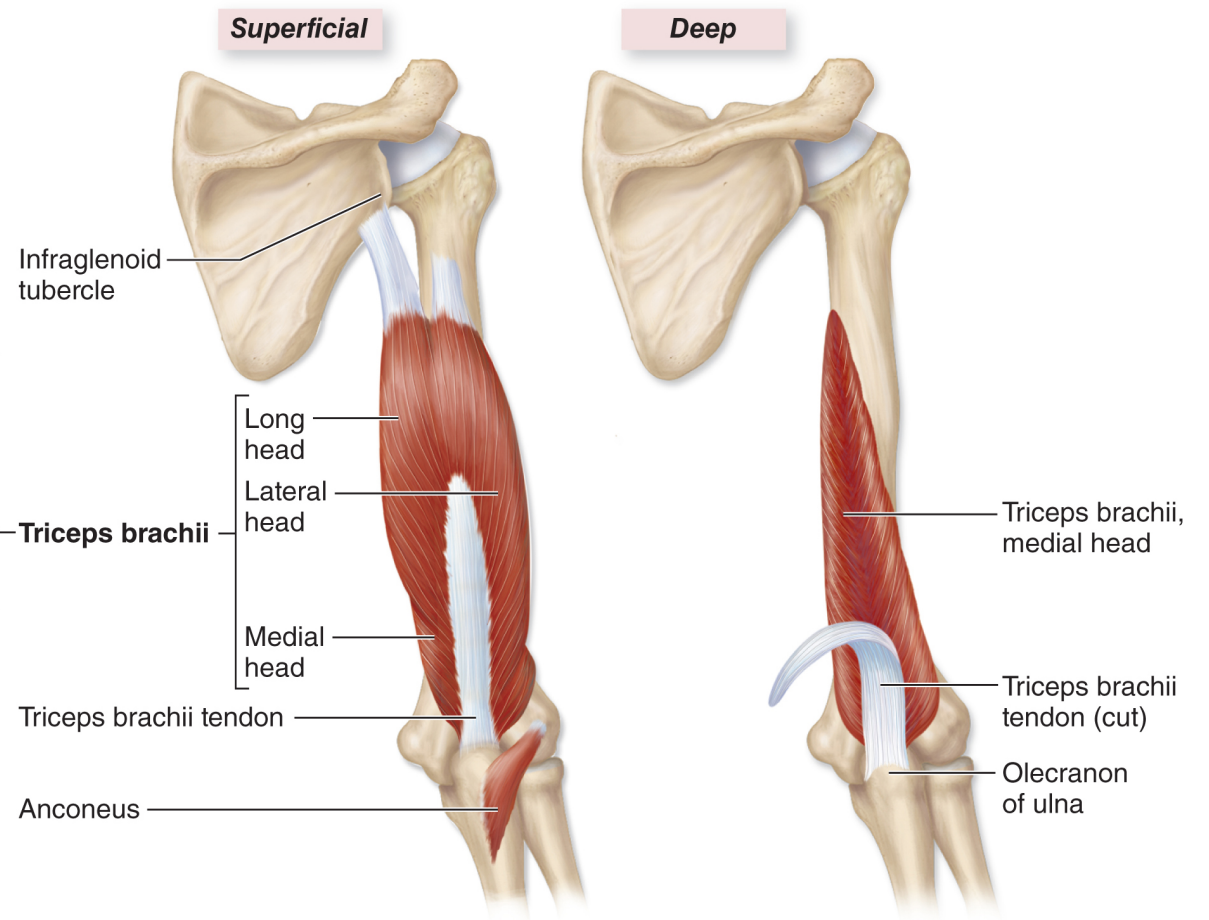

(b) Posterior muscles